a 造影 CT(軟部条件)

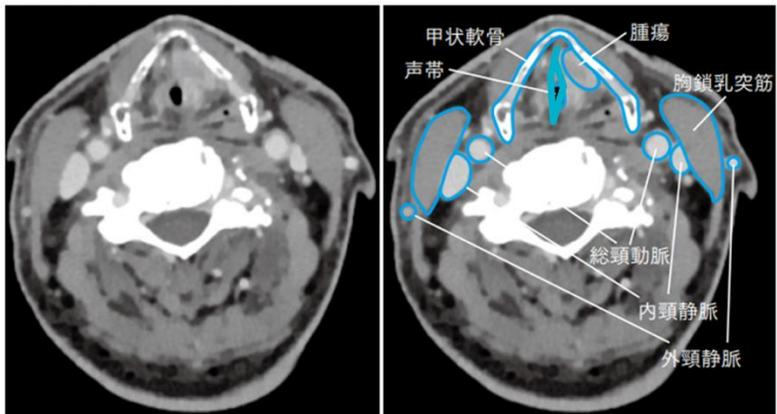

p. 35の症例4のa 造影CT (軟部条件)  
声帯の輪郭を修正

c 造影 CT



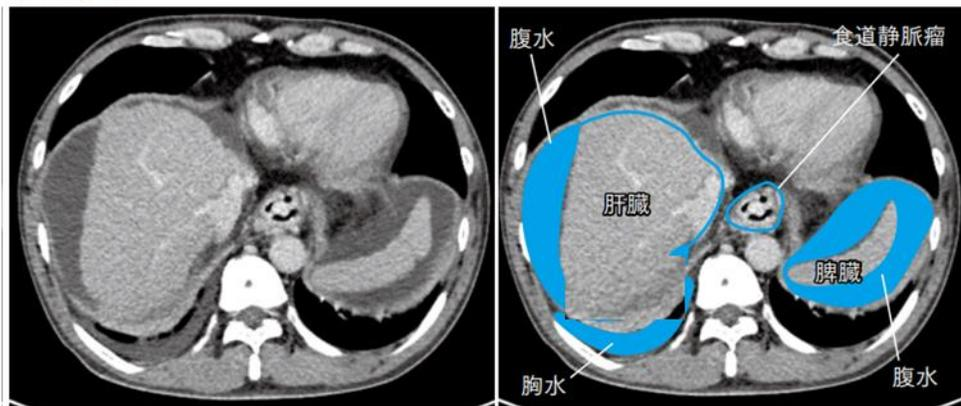

p. 93の症例1の続きのc 造影CT  
腹水の輪郭を修正



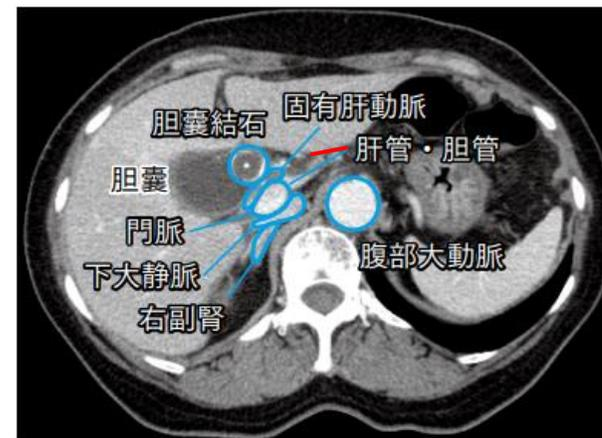

p. 104の症例2のb 造影CT  
肝管・胆管を示す線を修正 (赤線)